Pharynx

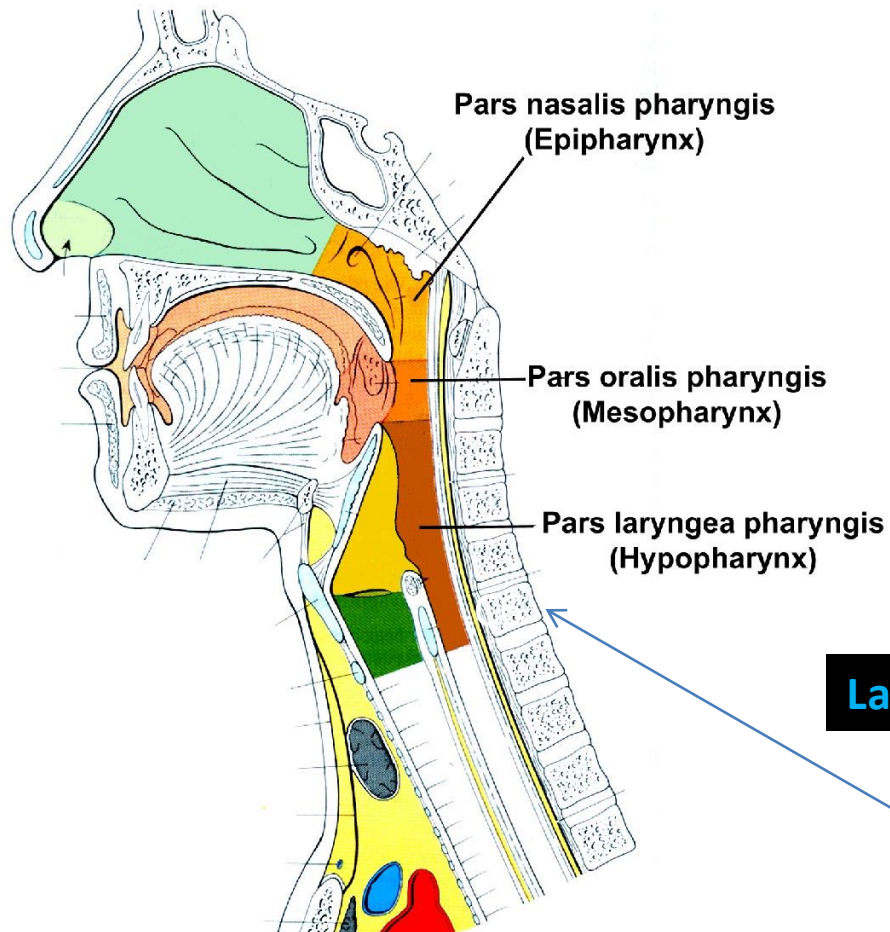

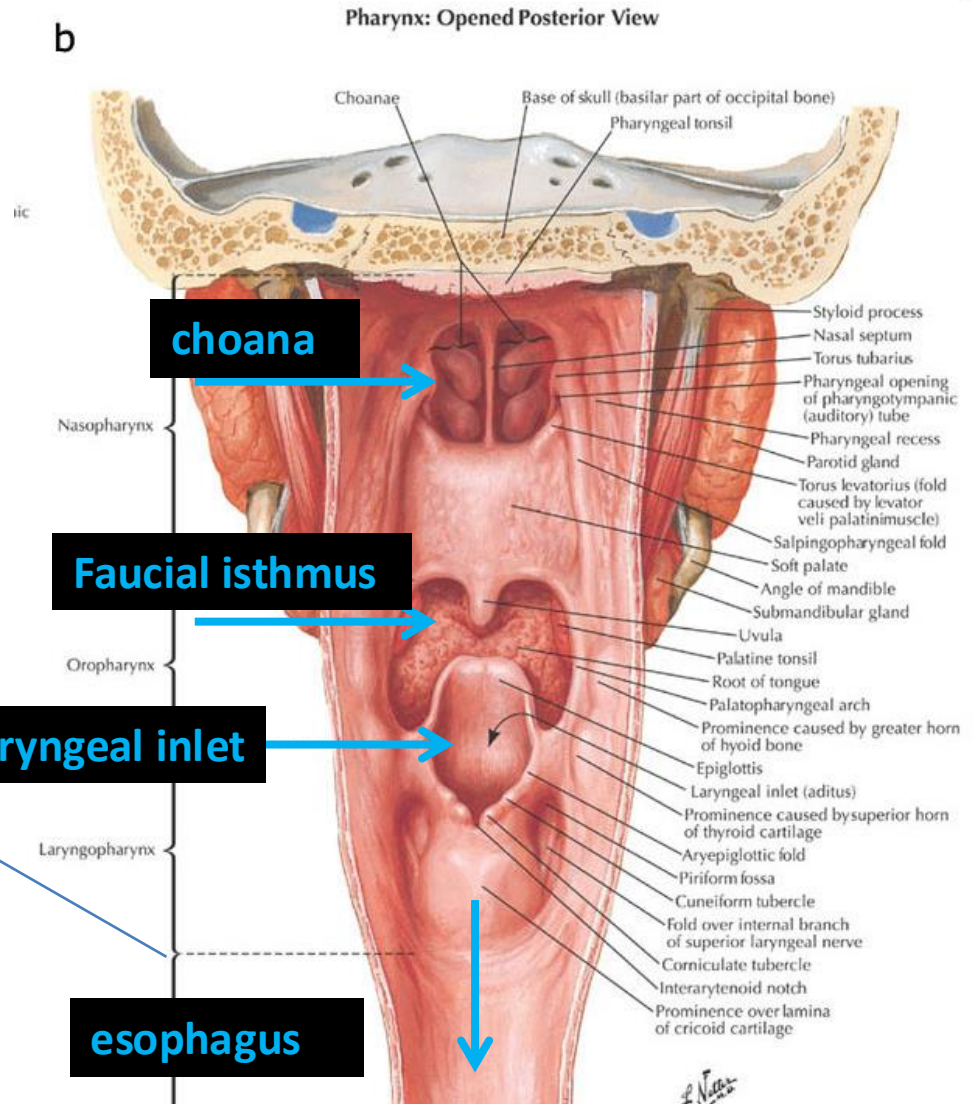

Sp. retropharyngeale

- behind pharynx and oesophagus
- In front of fascia alaris (danger space)
- From base of skull until T1-T2



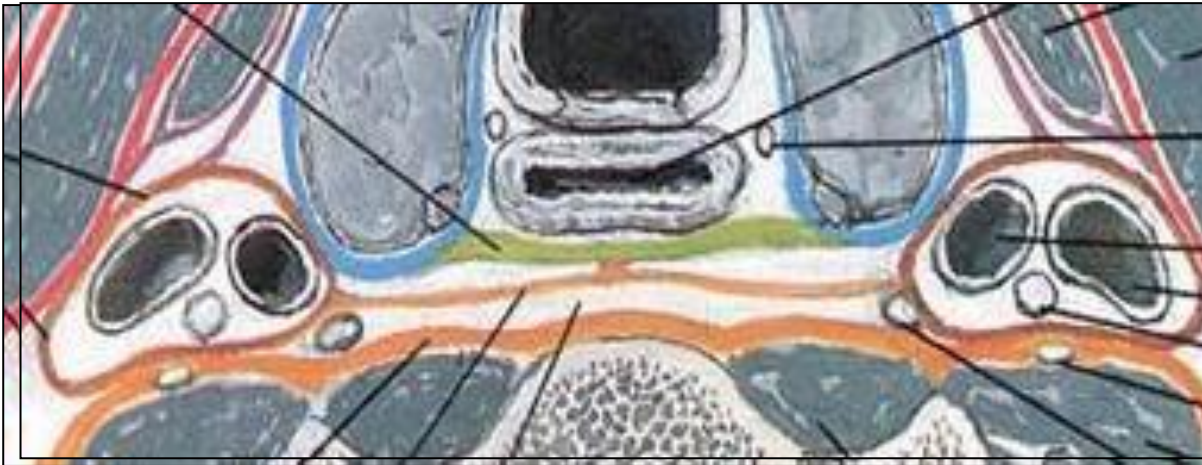

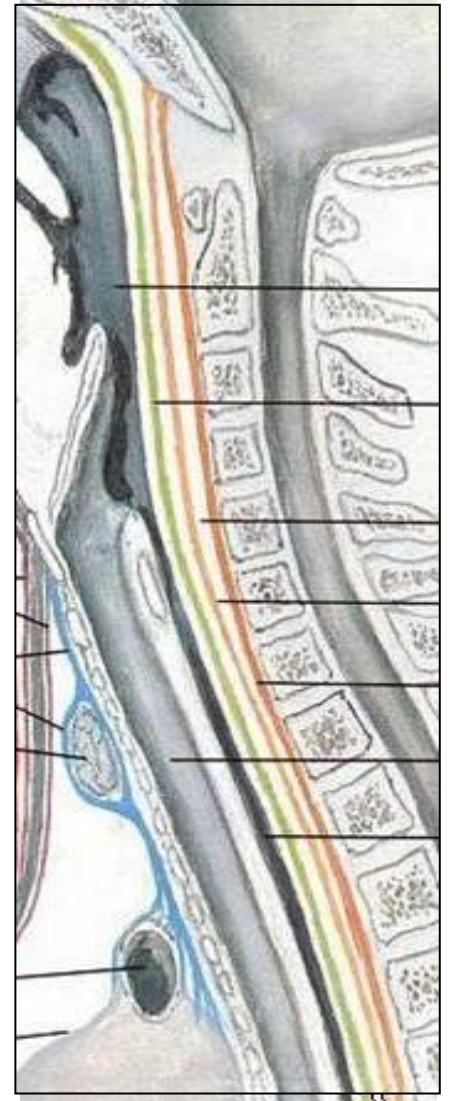

Sagittal plane



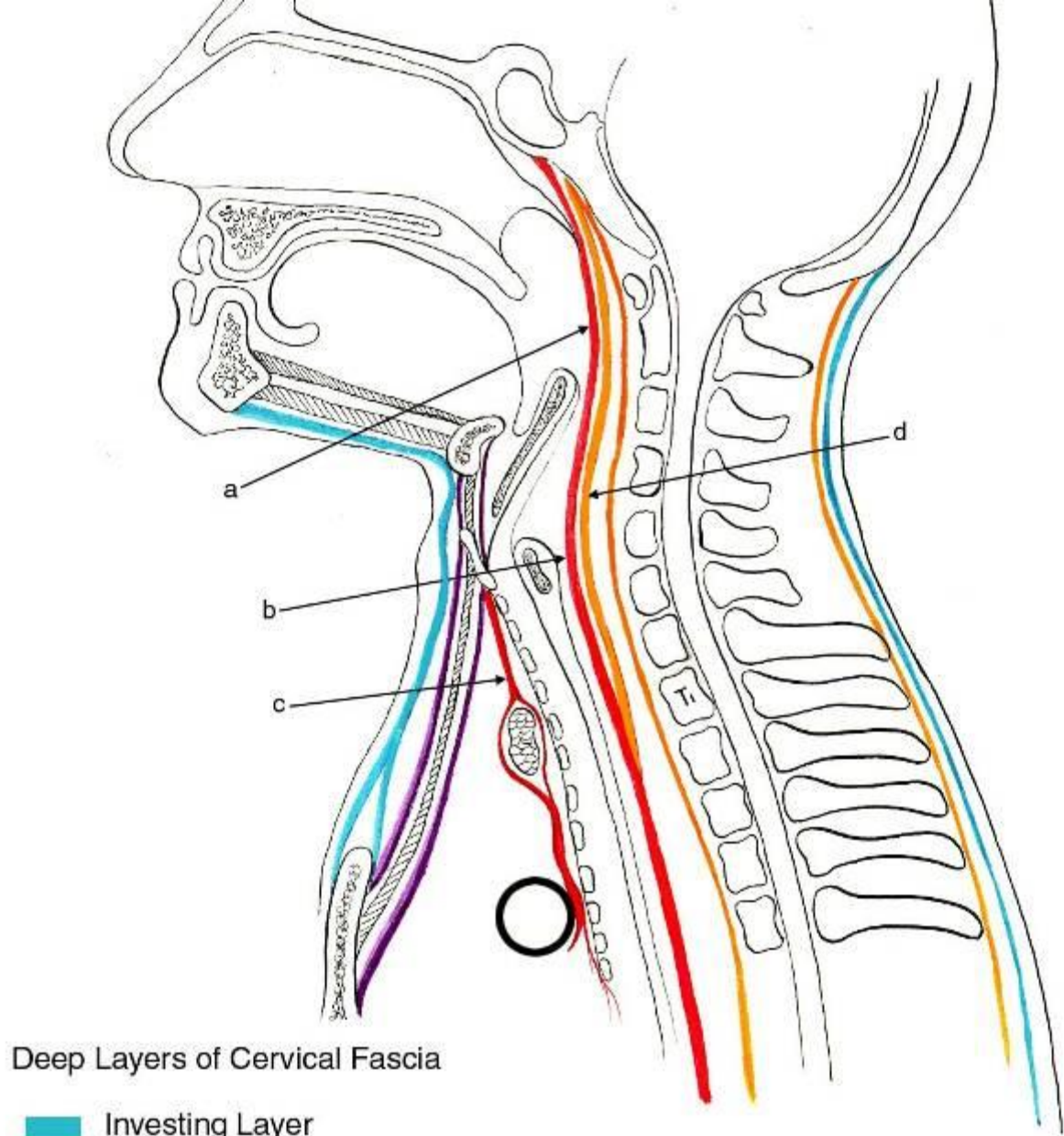

Deep Layers of Cervical Fascia

Investing Layer

Middle Layer

Visceral Layer

a- Pharyngeal fascia

b- Retrovisceral (esophageal) fascia

c- Pretracheal fascia

Vertebral Layer

d- Alar fascia

Danger space

- Anterior border: fascia alaris
Posterior border fascia
prevertebralis
- Between the base of the skull
and the diaphragma



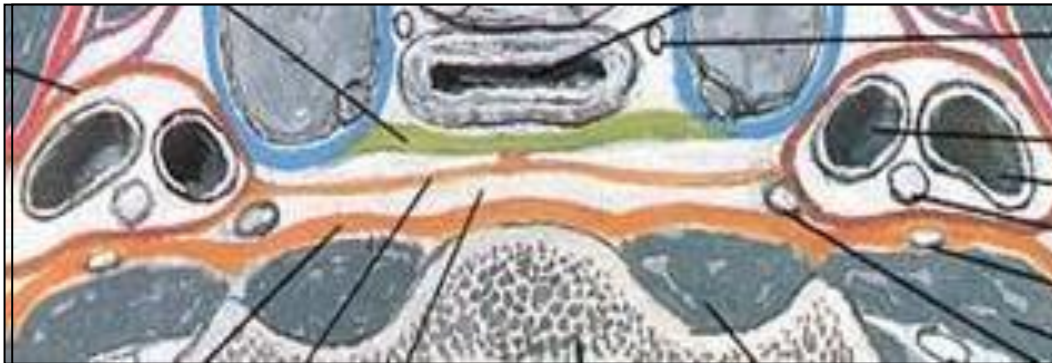

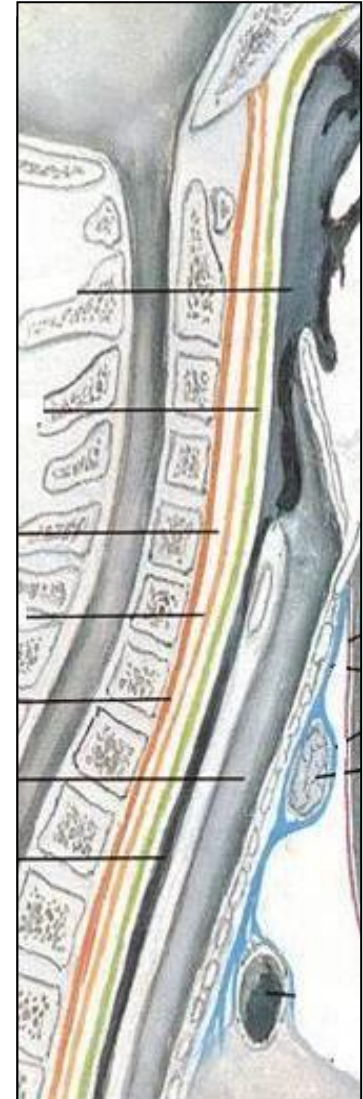

Sp. prevertebrale

- art. vertebralis,
- plexus brachialis, n. phrenicus
- Scalenus and prevertebral muscles,
- vertebrae



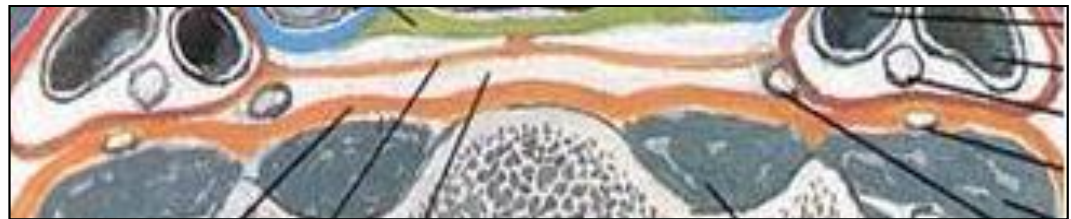

Pharynx



Esophagus

Danger space



**Mediastinum
posterior**

Sp. retropharyngeale



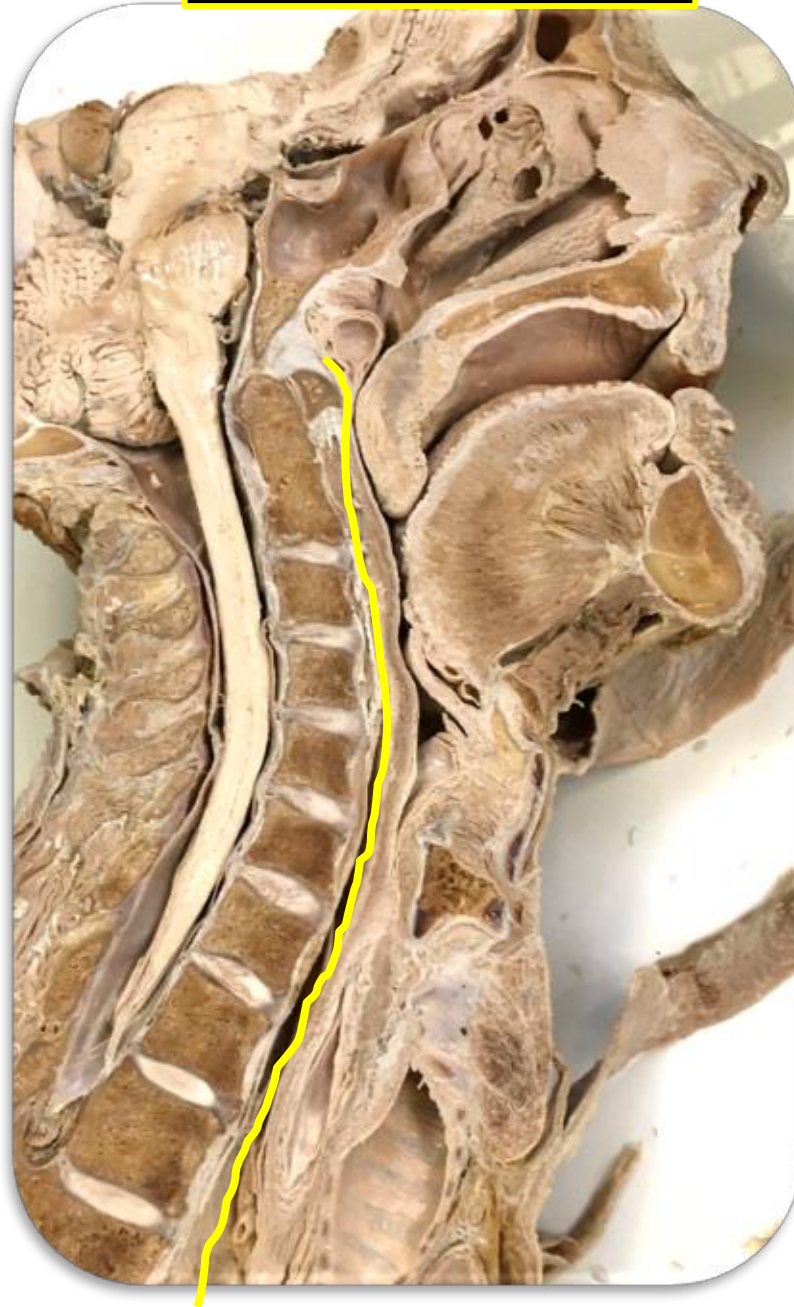

Cross section of the final exam: C1 level

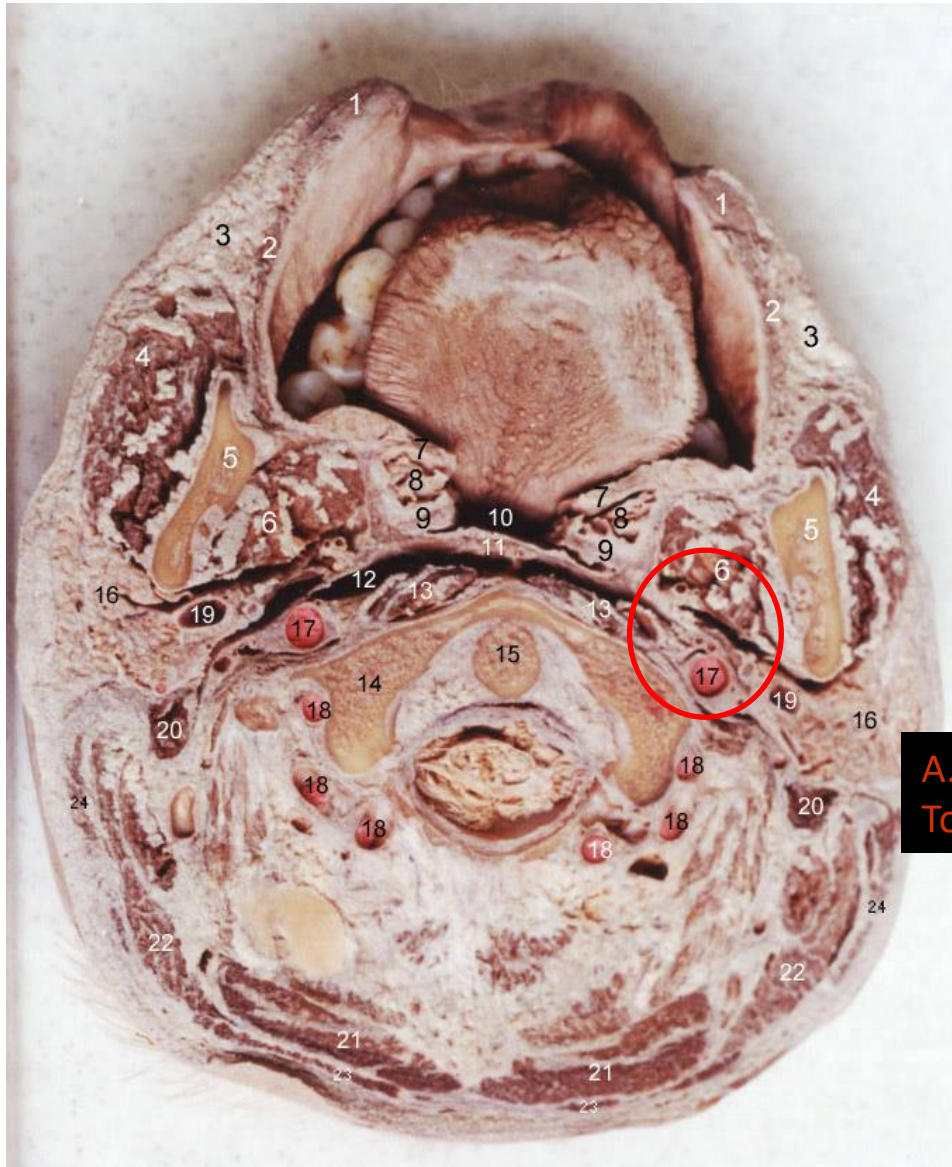

1. M. orbicularis oris
2. M. buccinator
3. Corpus adiposum buccae
4. M. masseter
5. Ramus mandibulae
6. M. pterygoideus med.
7. M. palatoglossus
8. Tonsilla palatina
9. M. palatopharyngeus
10. Isthmus faucium
11. M. constrictor pharyngis
12. Sp. retropharyngeum
13. M. longus capitis
14. Atlas
15. Dens axis
16. Glandula parotidea
17. A. carotis interna
18. A. vertebralis
19. A. carotis externa
20. M. digastricus vent. post.
21. M. semispinalis capitis
22. M. splenius capitis
23. M. trapezius
24. M. sternocleidomast.

**A.carotis interna.
Tonsillectomia!!**

Signature
2005

Cross section of the final exam: C3 level



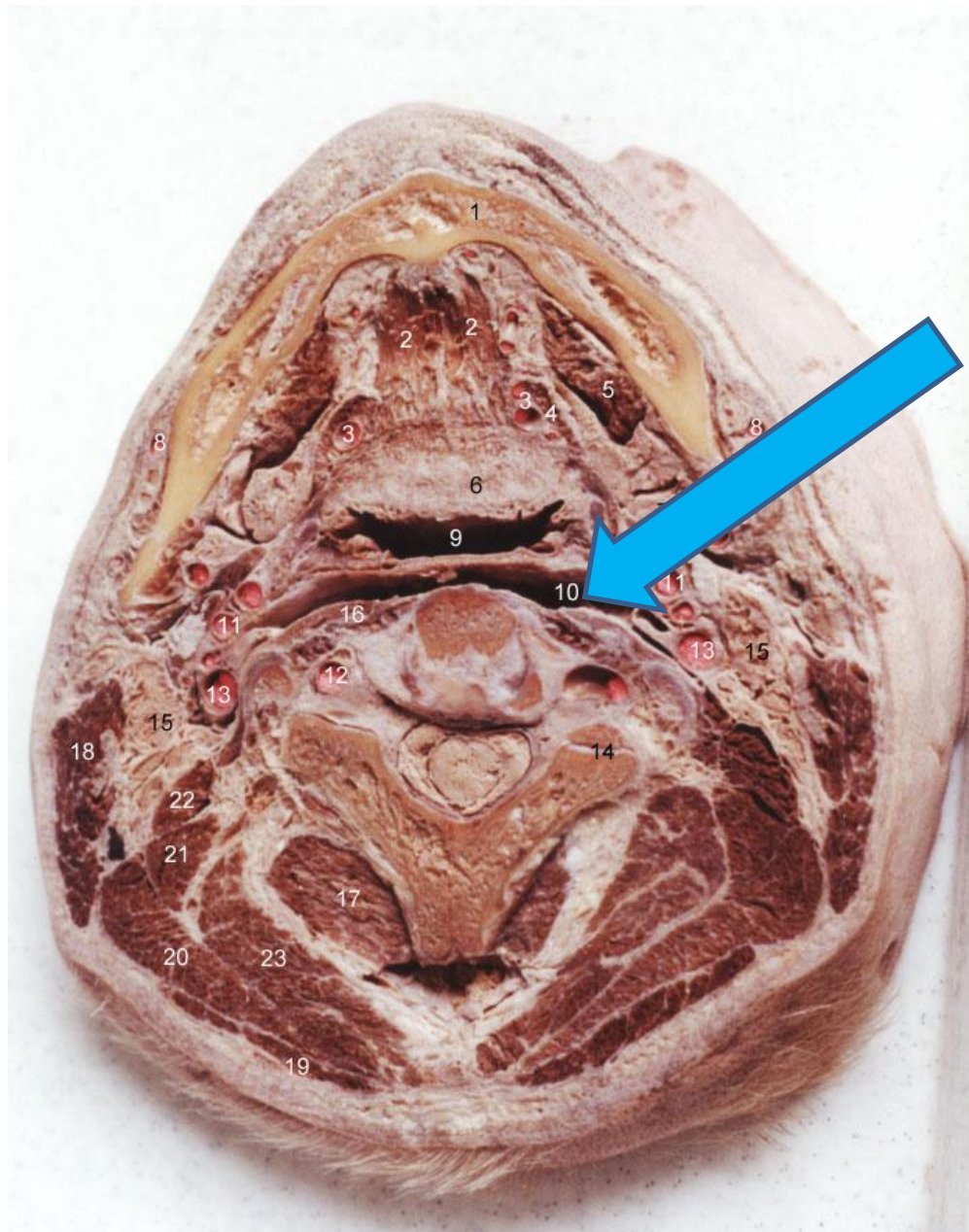

1. Mandibula
2. M. genioglossus
3. A. lingualis
4. M. hyoglossus
5. M. mylohyoideus
6. Radix linguae
7. Glandula submandibularis
8. A. facialis
9. Pharynx, pars oralis
10. Spatium retropharyngeum
11. A. carotis externa
12. A. vertebralis
13. A. carotis interna
14. Art. zygapophysialis
15. Glandula parotidea
16. M. longus colli
17. M. semispinalis cervicis
18. M. sternocleidomastoideus
19. M. trapezius
20. M. splenius capitis
21. M. longissimus capitis
22. M. levator scapulae
23. M. semispinalis capitis

Signature
2005